

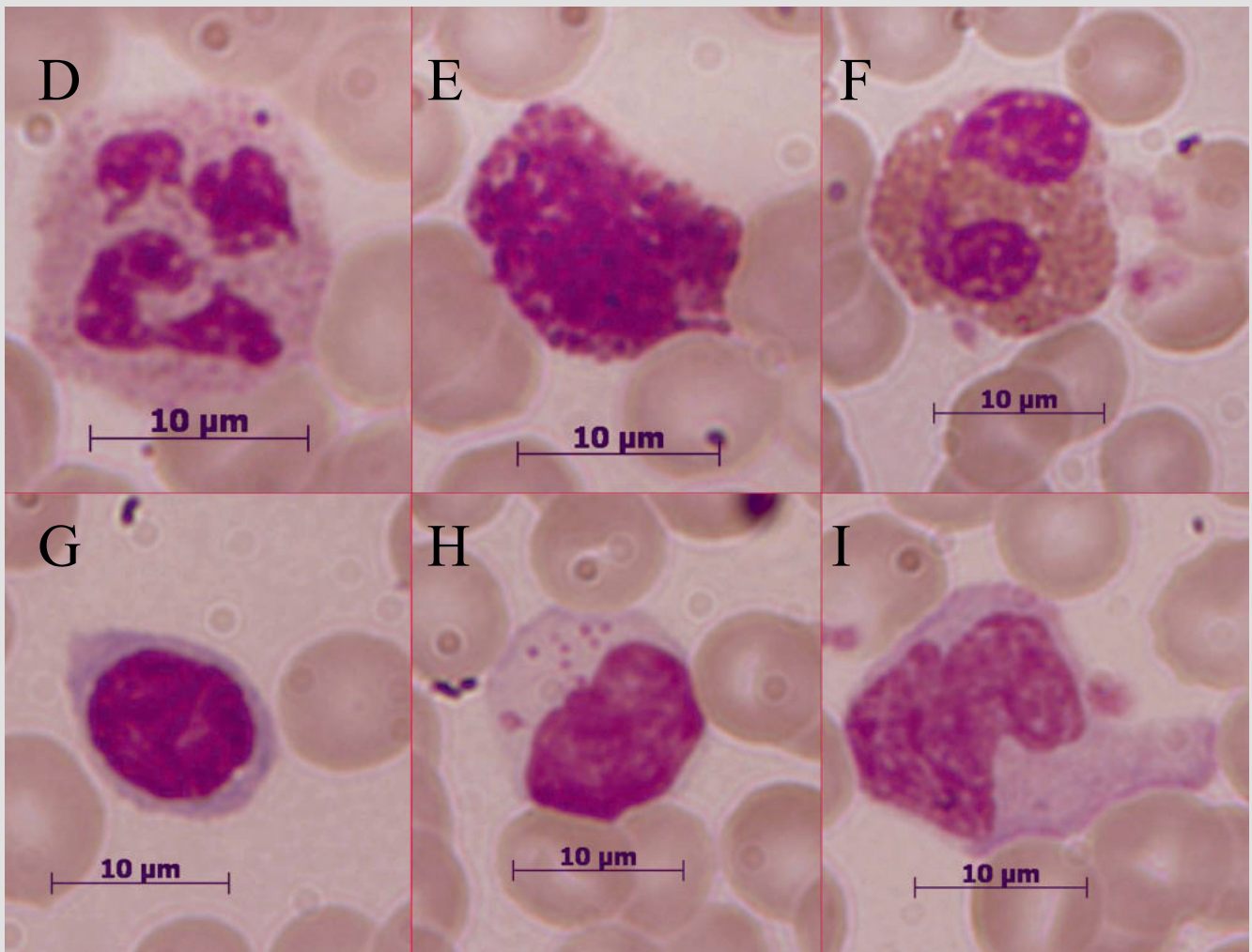
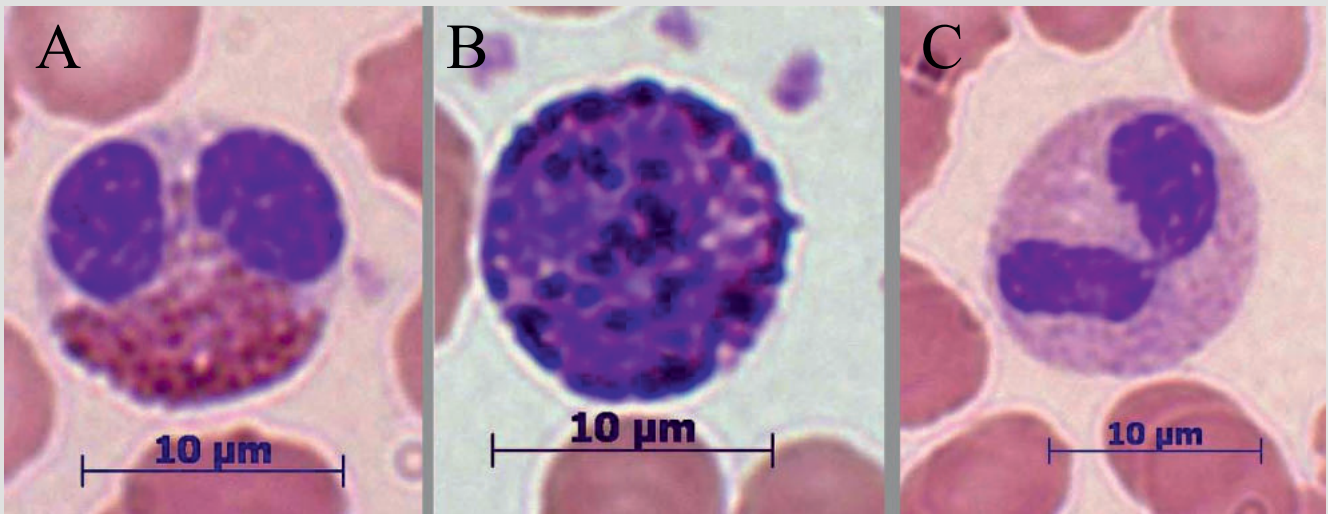


Foto oben

- A) Eosinophiler
- B) Basophiler
- C) Segmentkerniger

Foto unten

- D) Segmentkerniger
- E) Basophiler
- F) Eosinophiler
- G) Standardlymphozyt
- H) Standardlymphozyt mit Granula
- I) Monozyt