Pseudozylinder



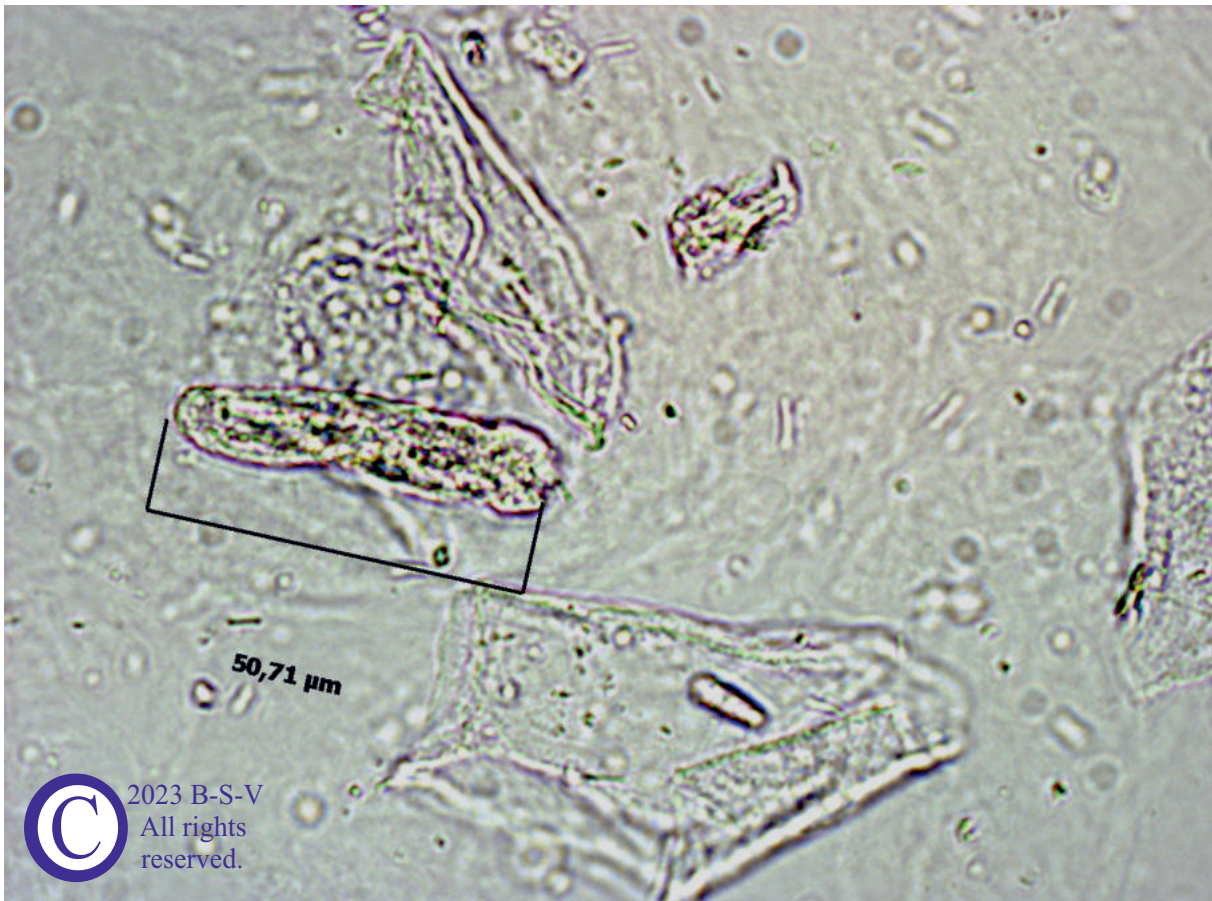

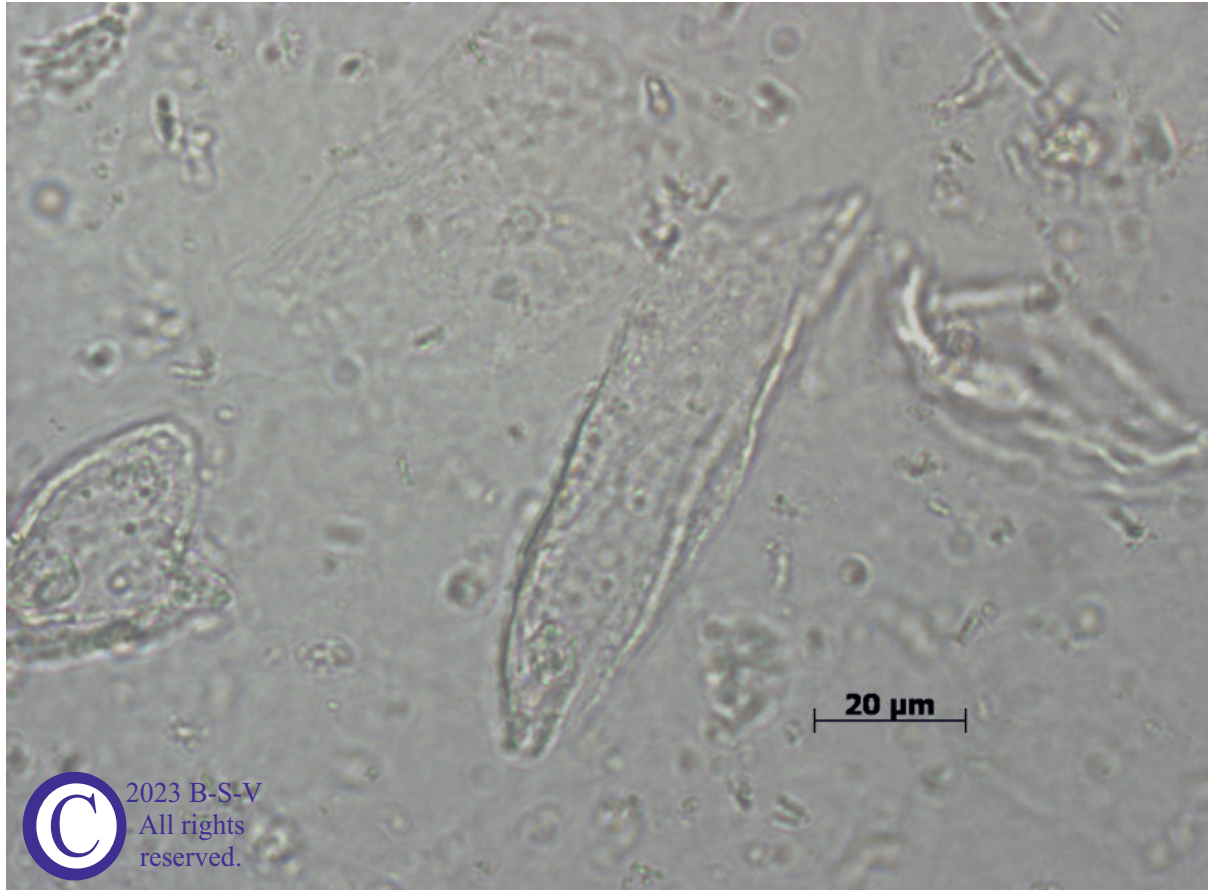

ungünstig lagernde Plattenepithelien

Pseudozylinder



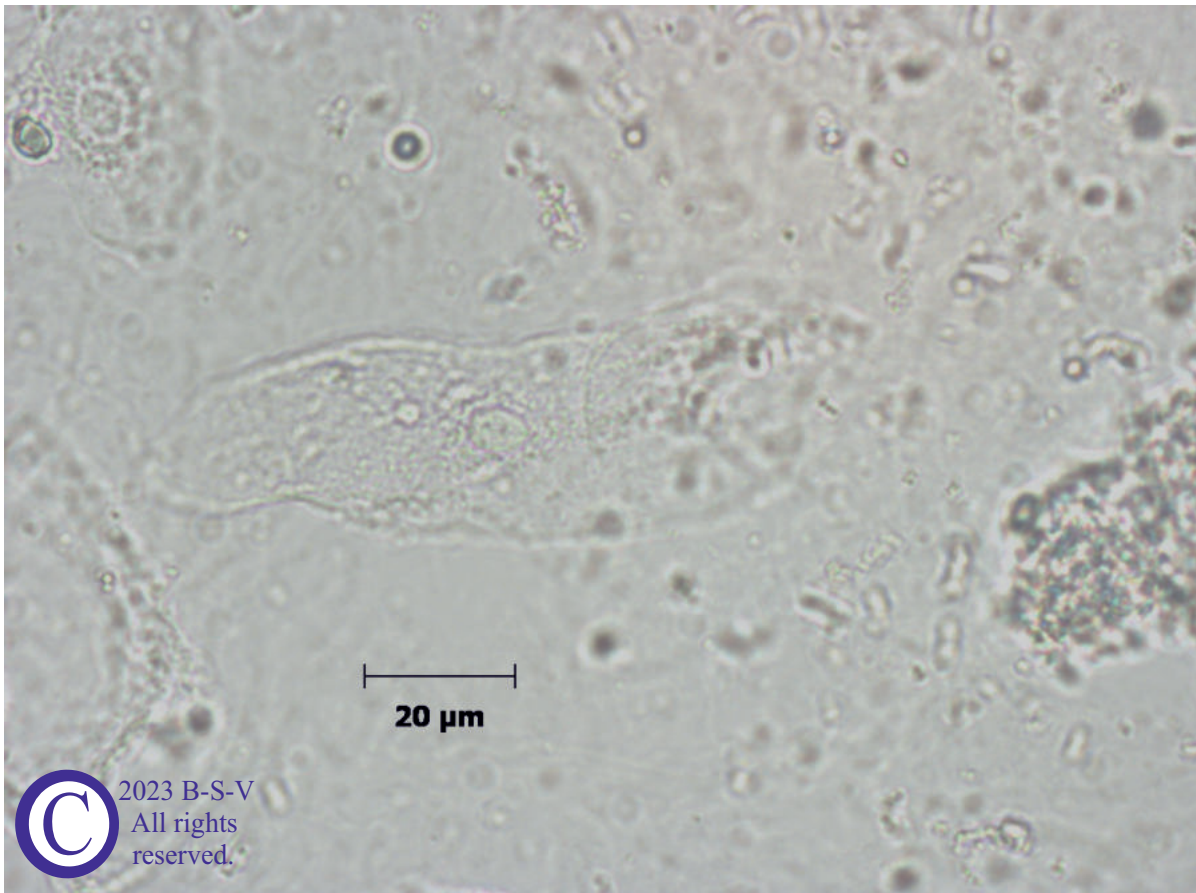

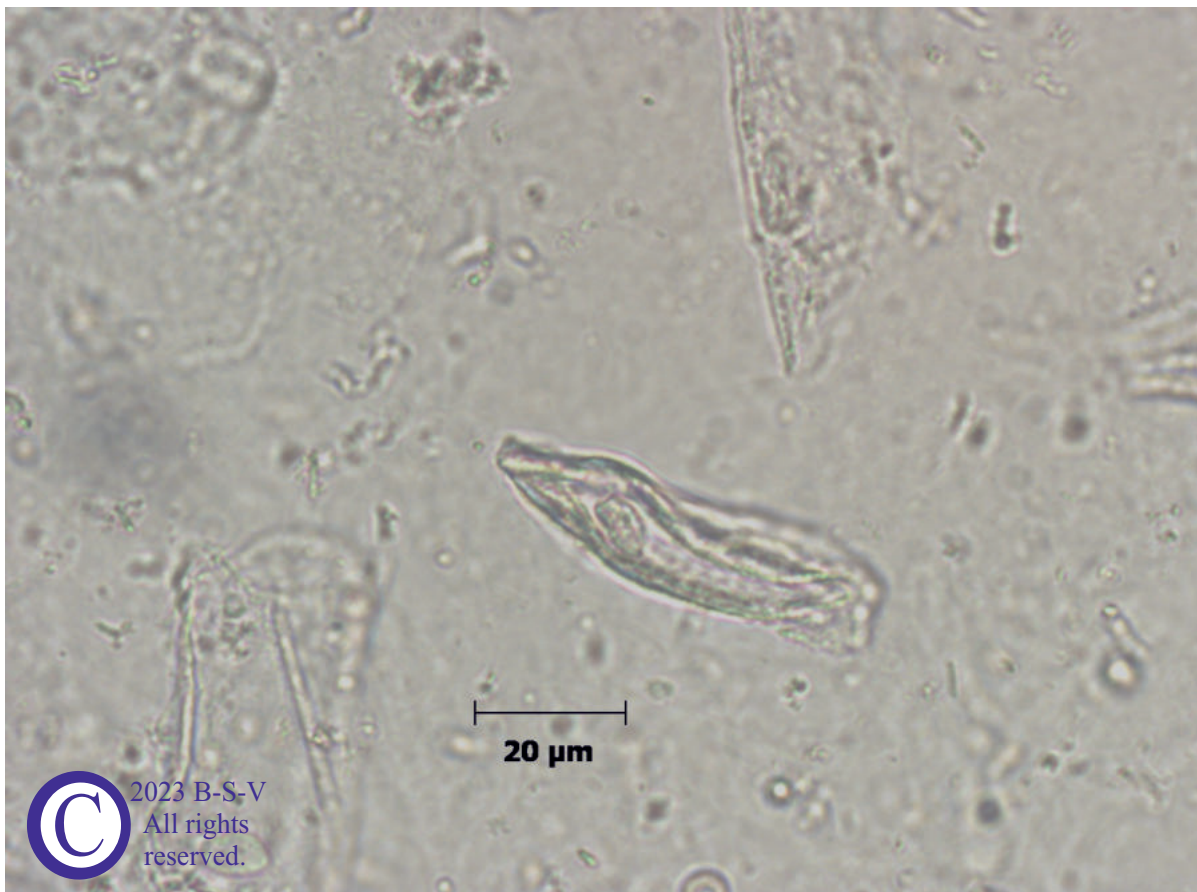

ungünstig lagernde Plattenepithelien

Pseudozylinder



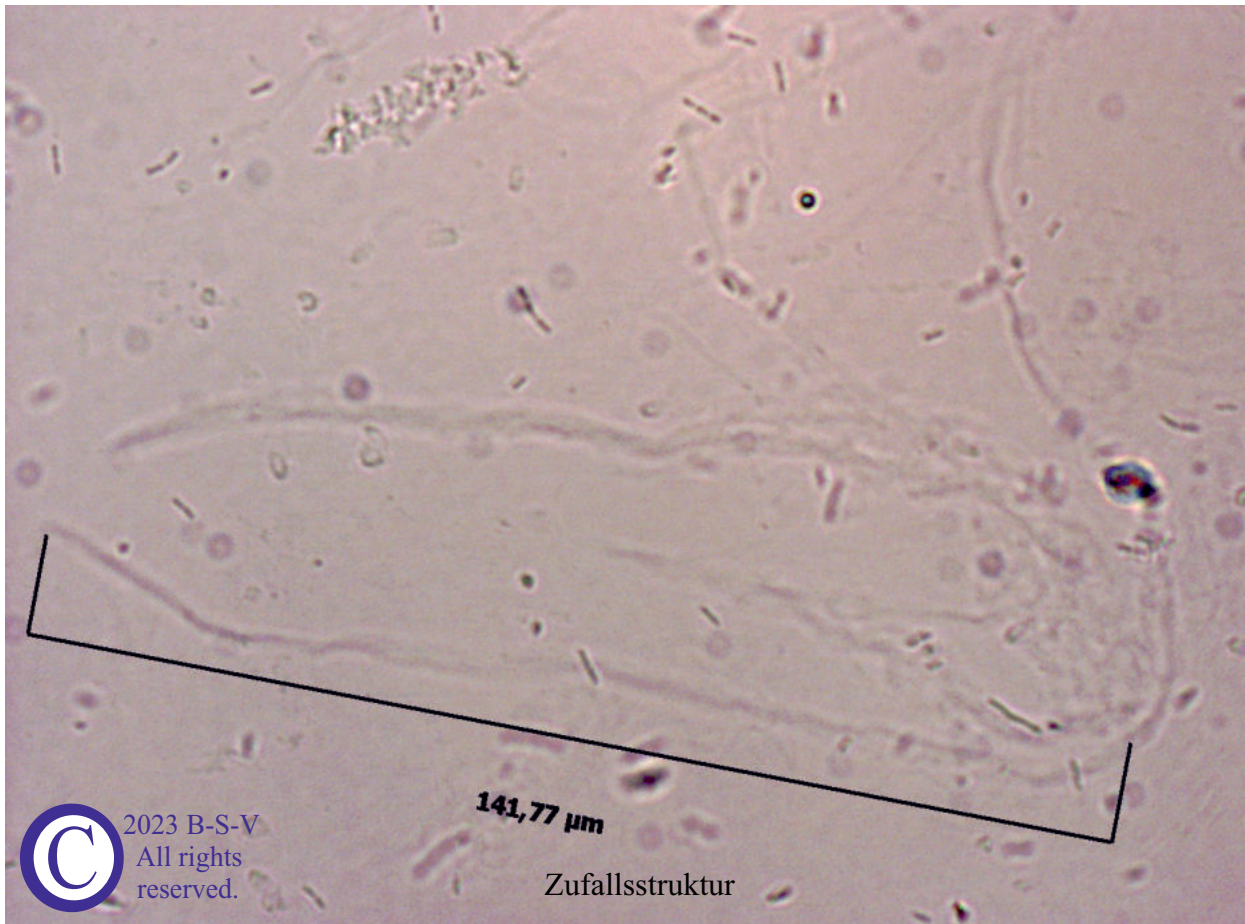

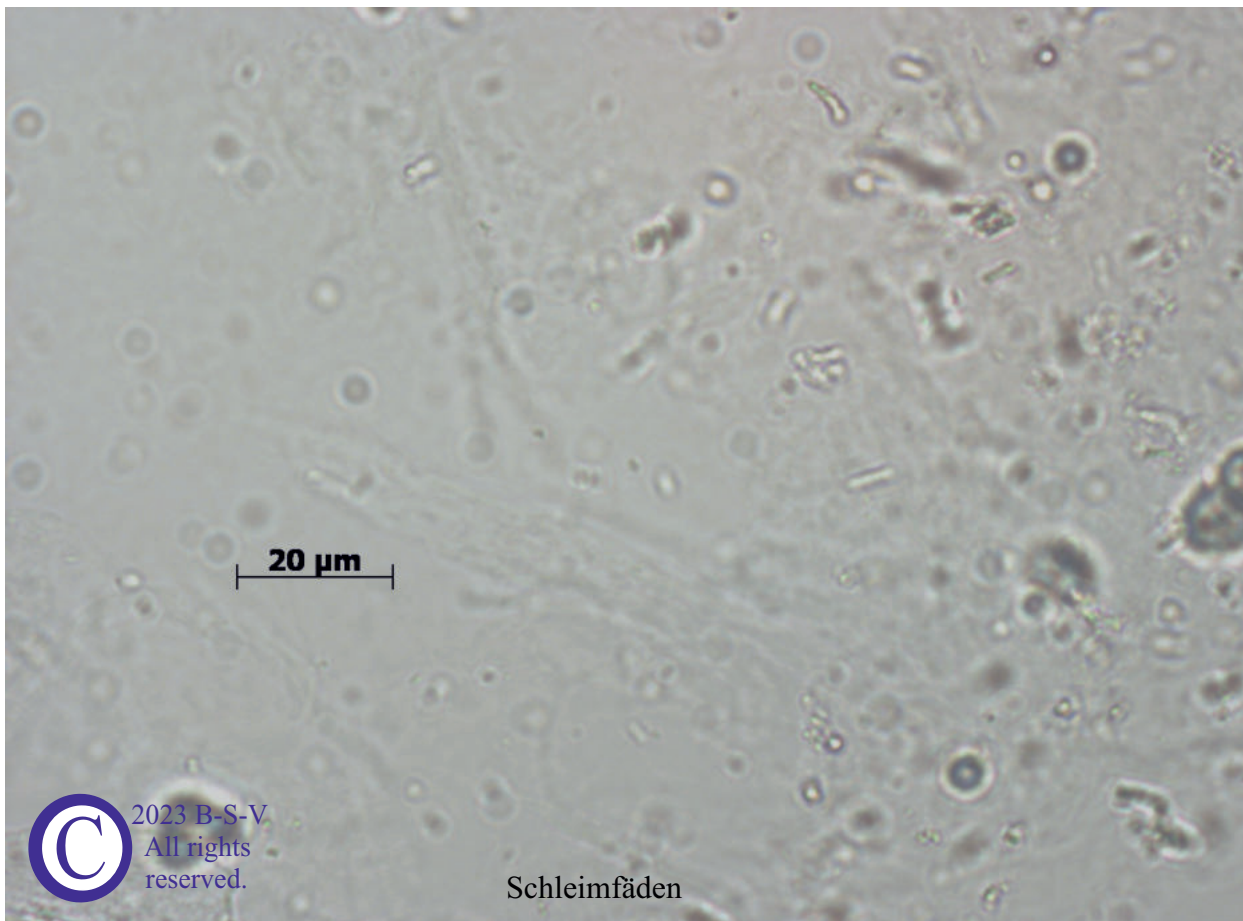

Pseudozylinder



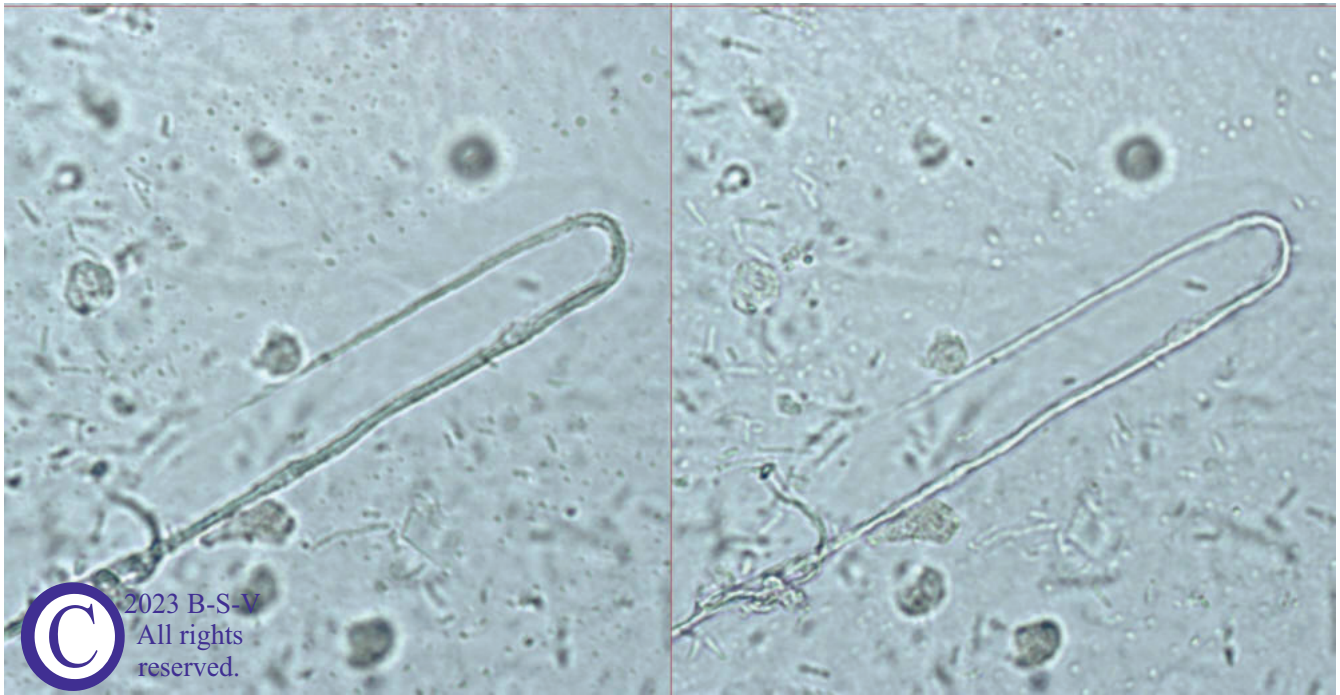

Verunreinigung durch Fremdmaterial

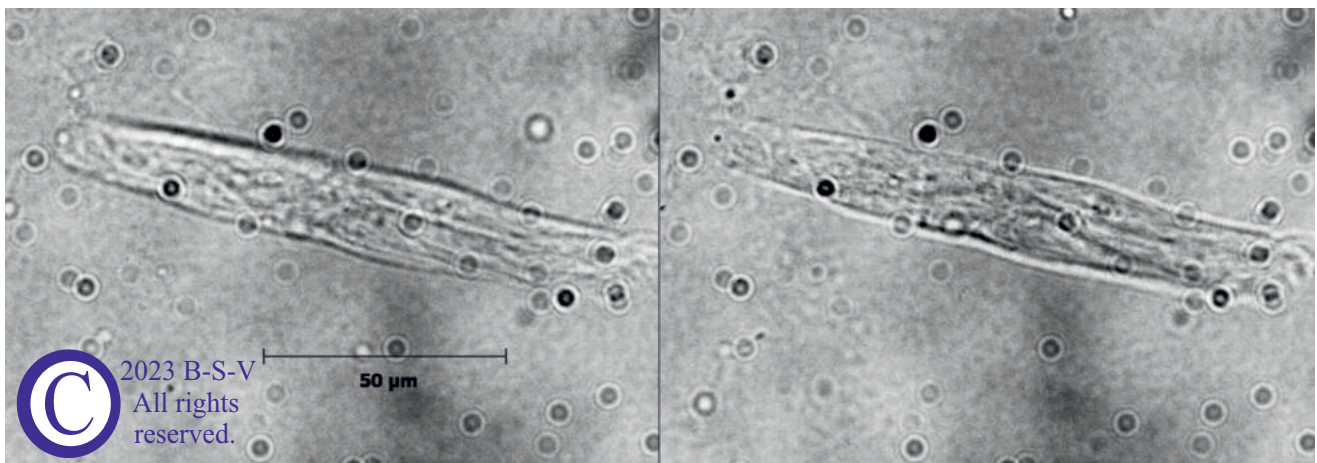

fadenartiger Schleim

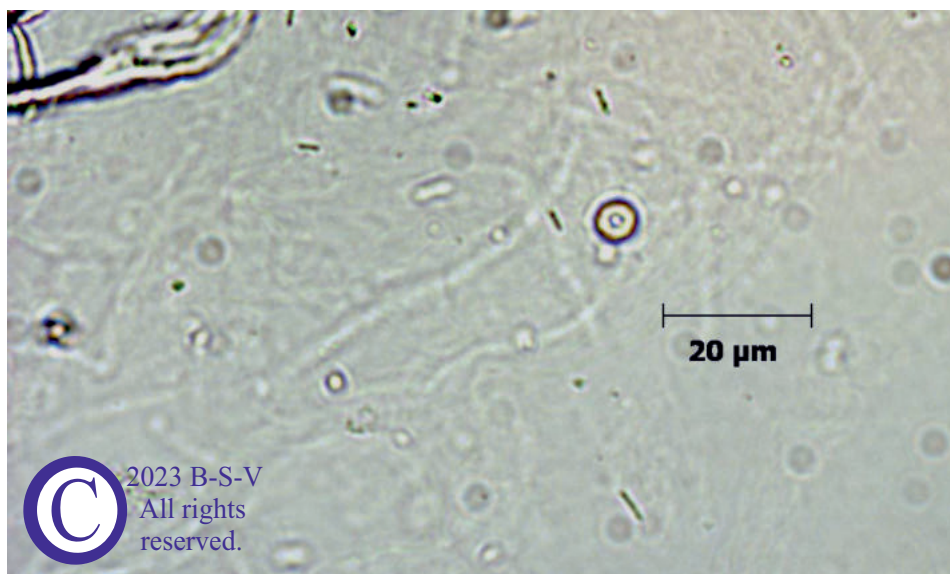

Zufallsgebilde durch Schleimfäden

Pseudozylinder



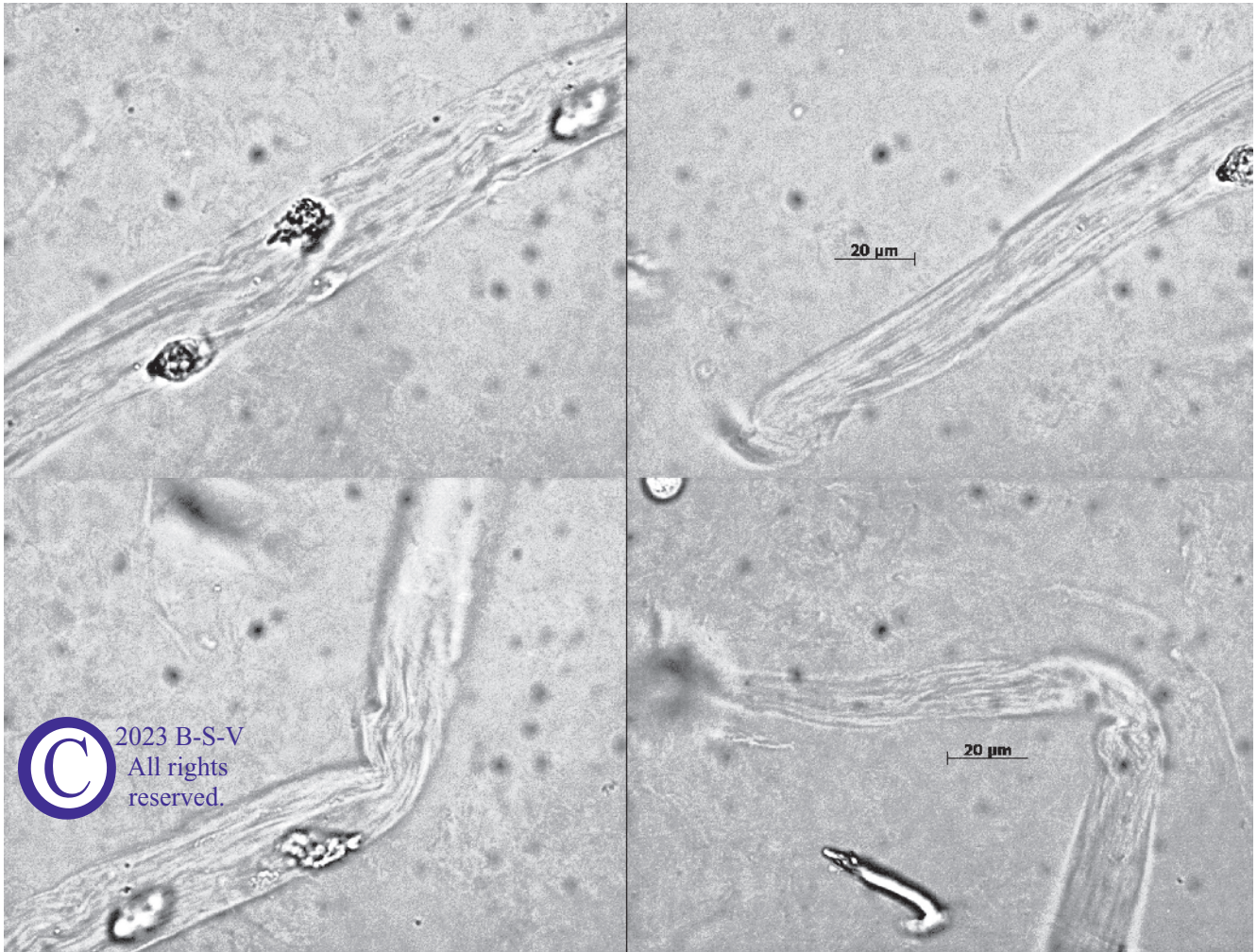

vier Fotos eines kräftigen Schleimfadens



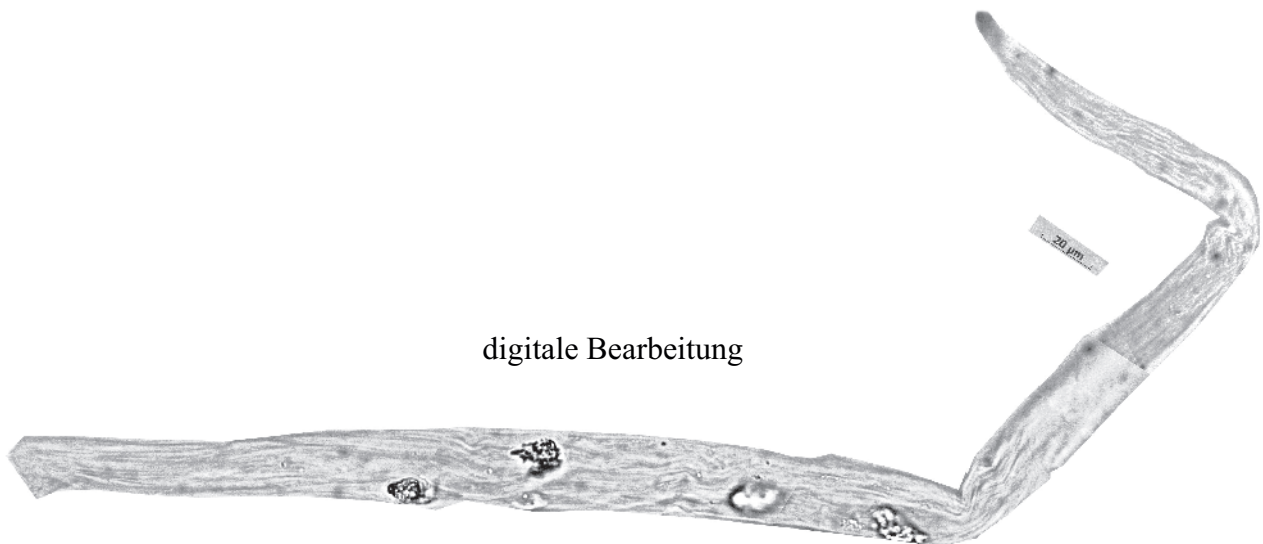

digitale Bearbeitung

Schleimfaden mit angelagerten Zellen

Pseudozylinder

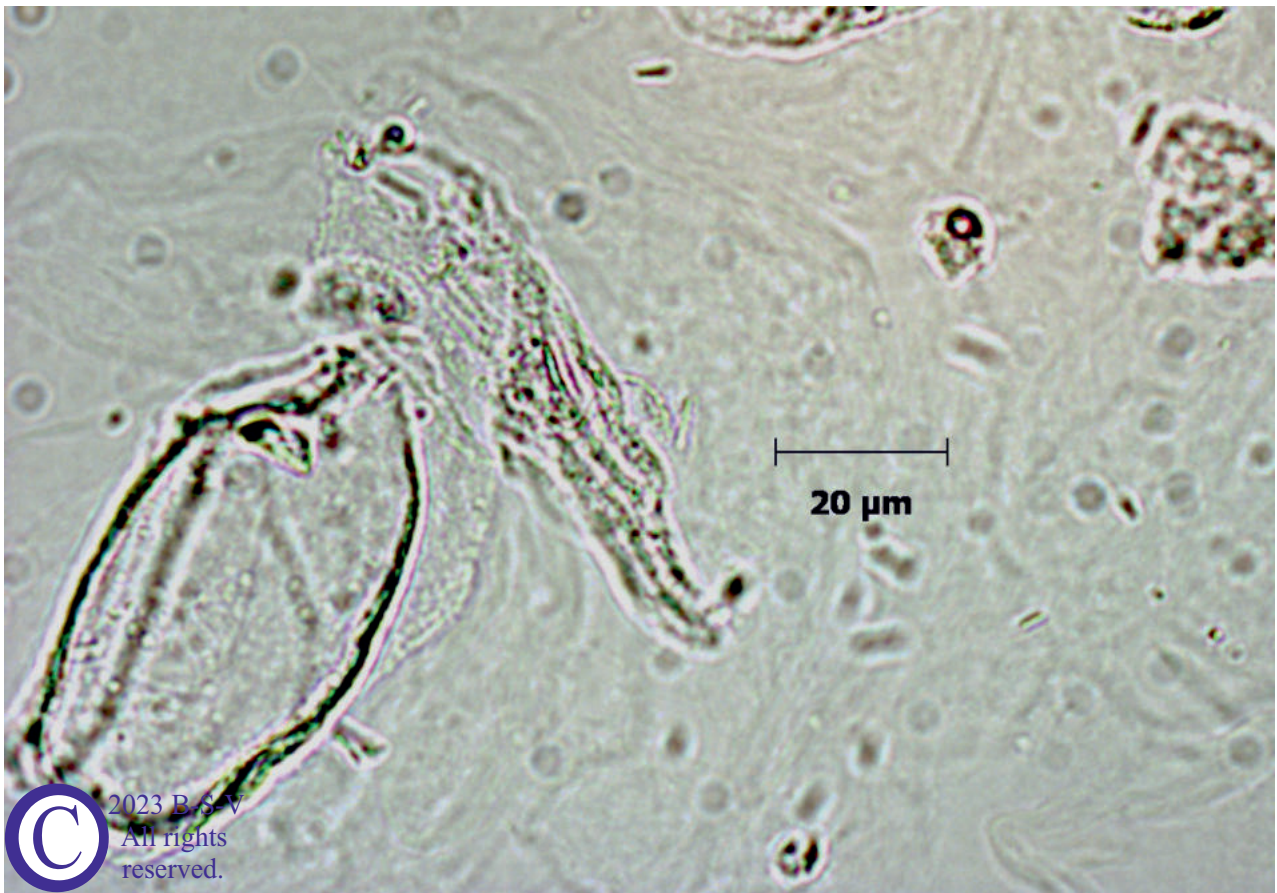

Schleim und ungünstig lagernde plattenepitheliale Zelle

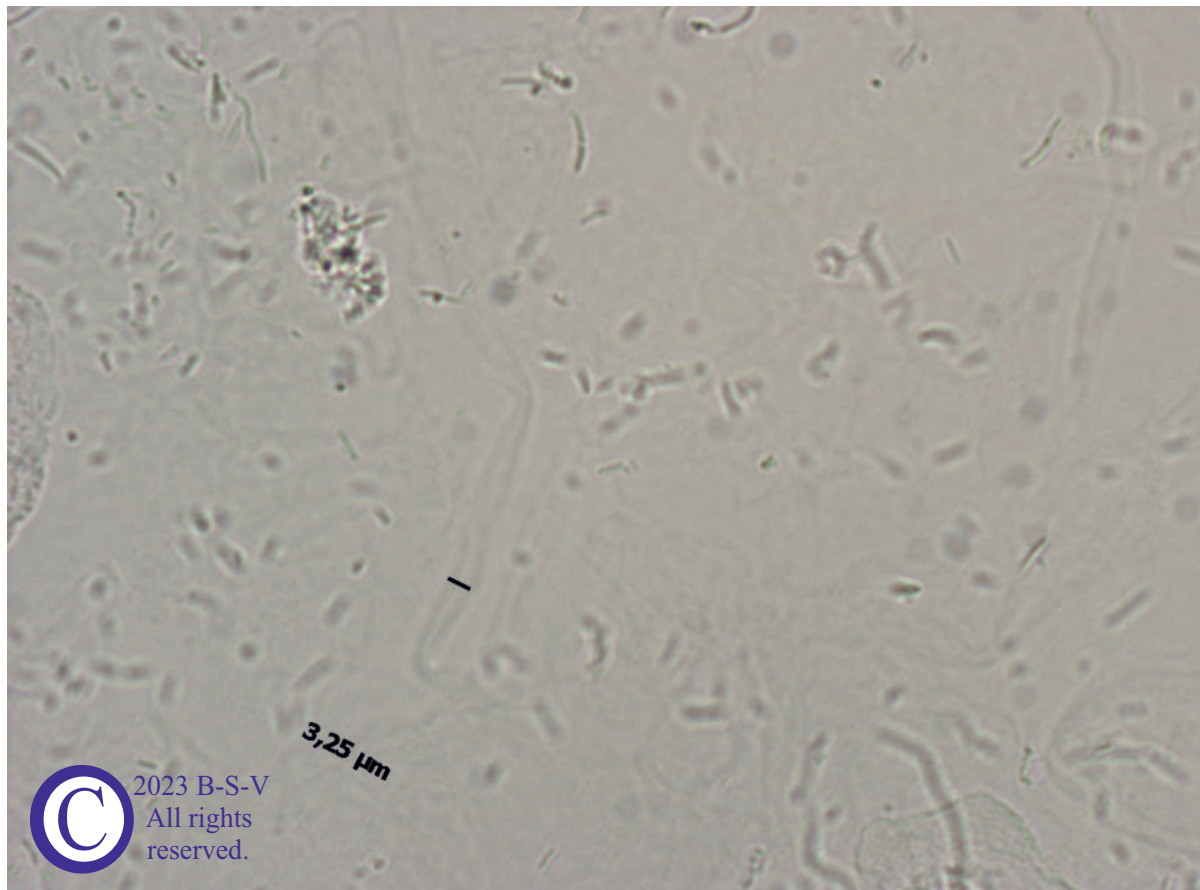

dünner Schleimfaden

Pseudozylinder



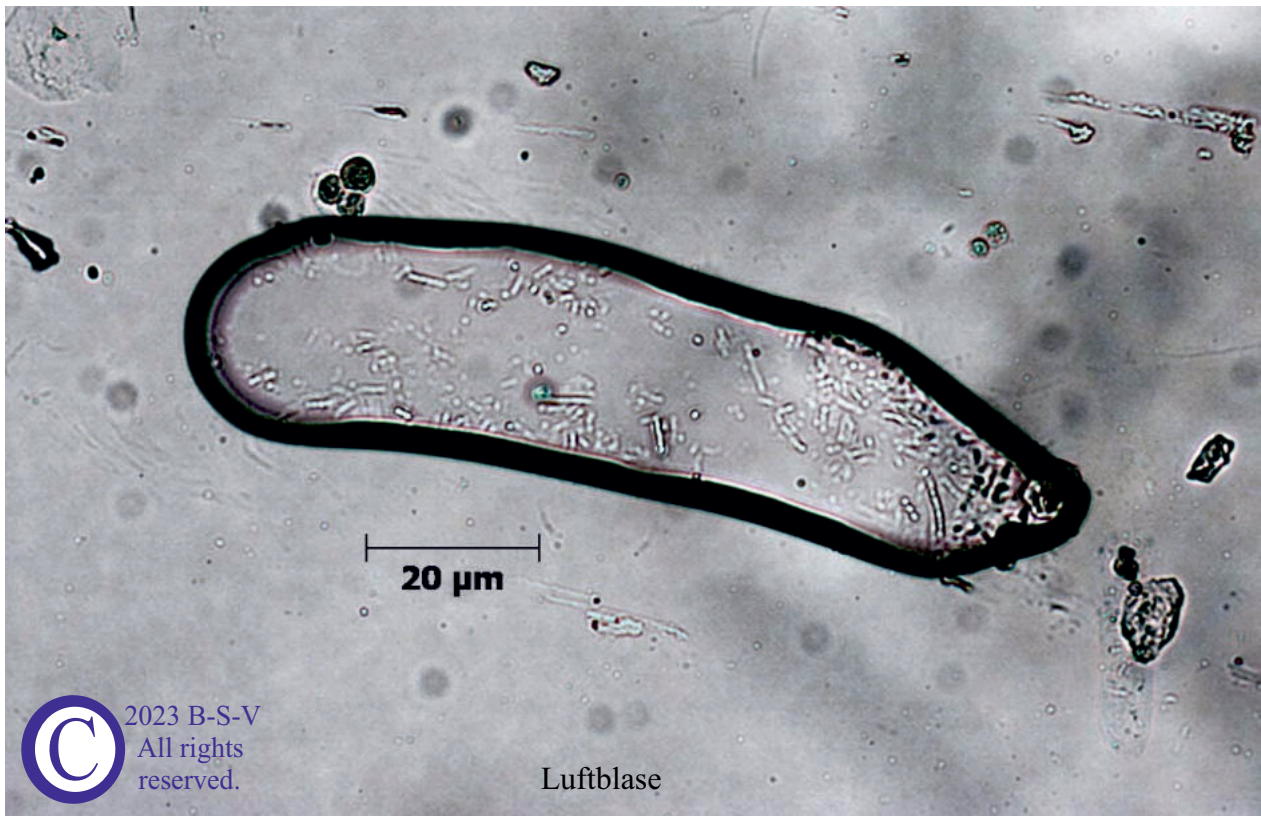

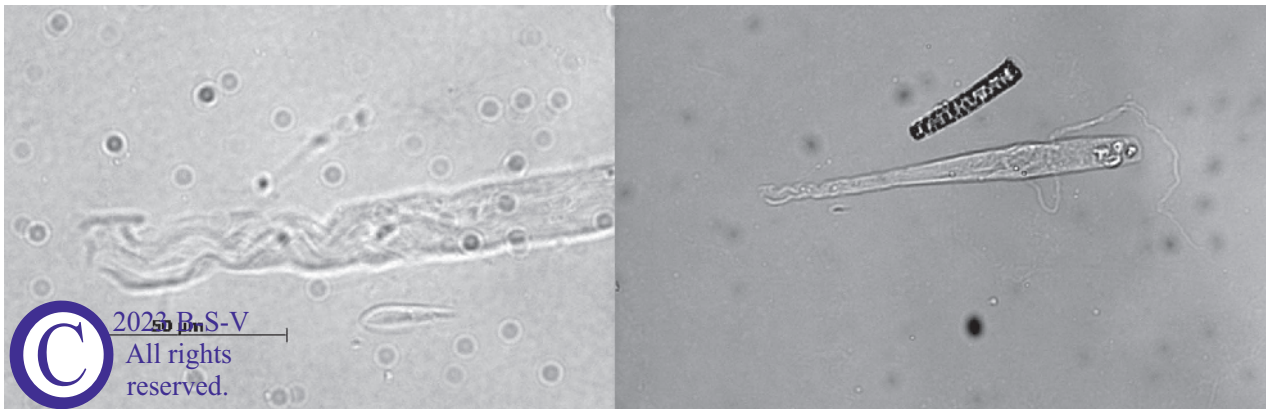

Schleimfaden

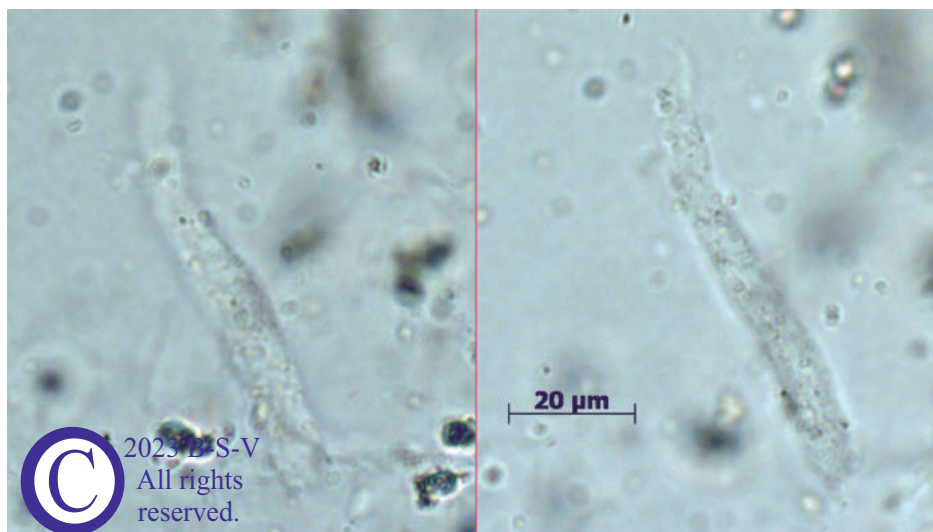

kleiner Schleimfaden in zwei Ebenen

Pseudozylinder

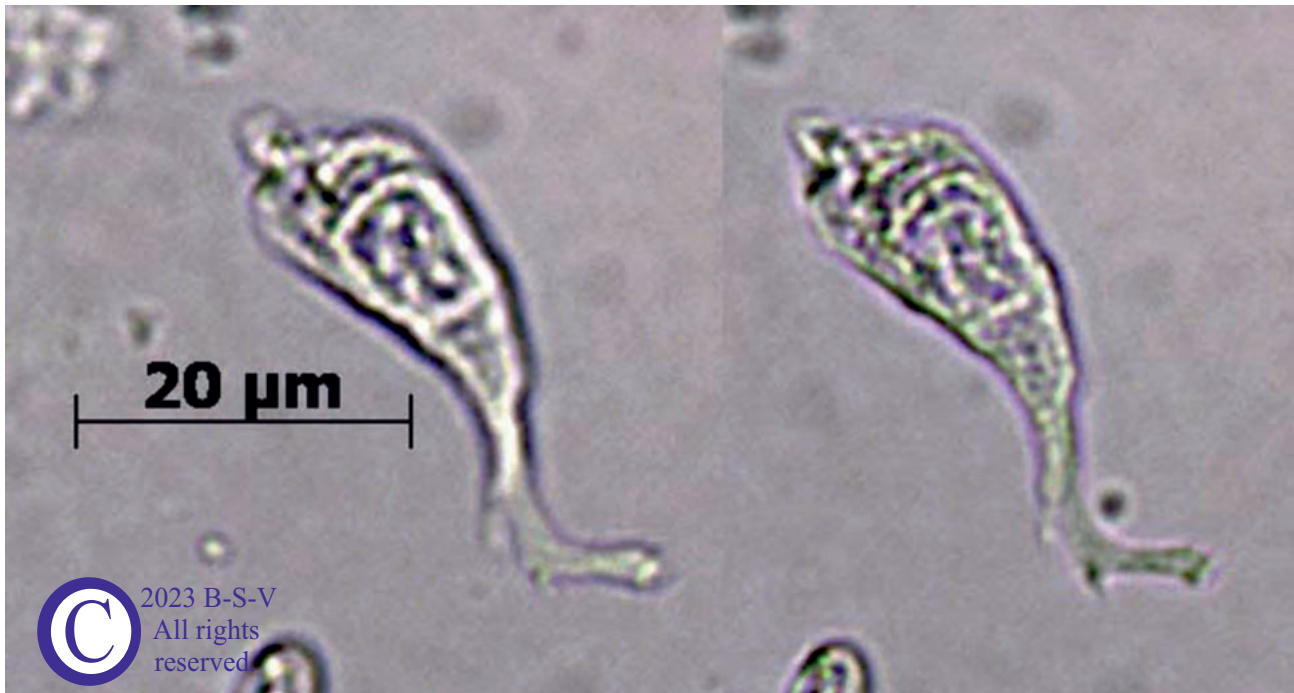

entzündliche degenerierte Zelle des Urothels

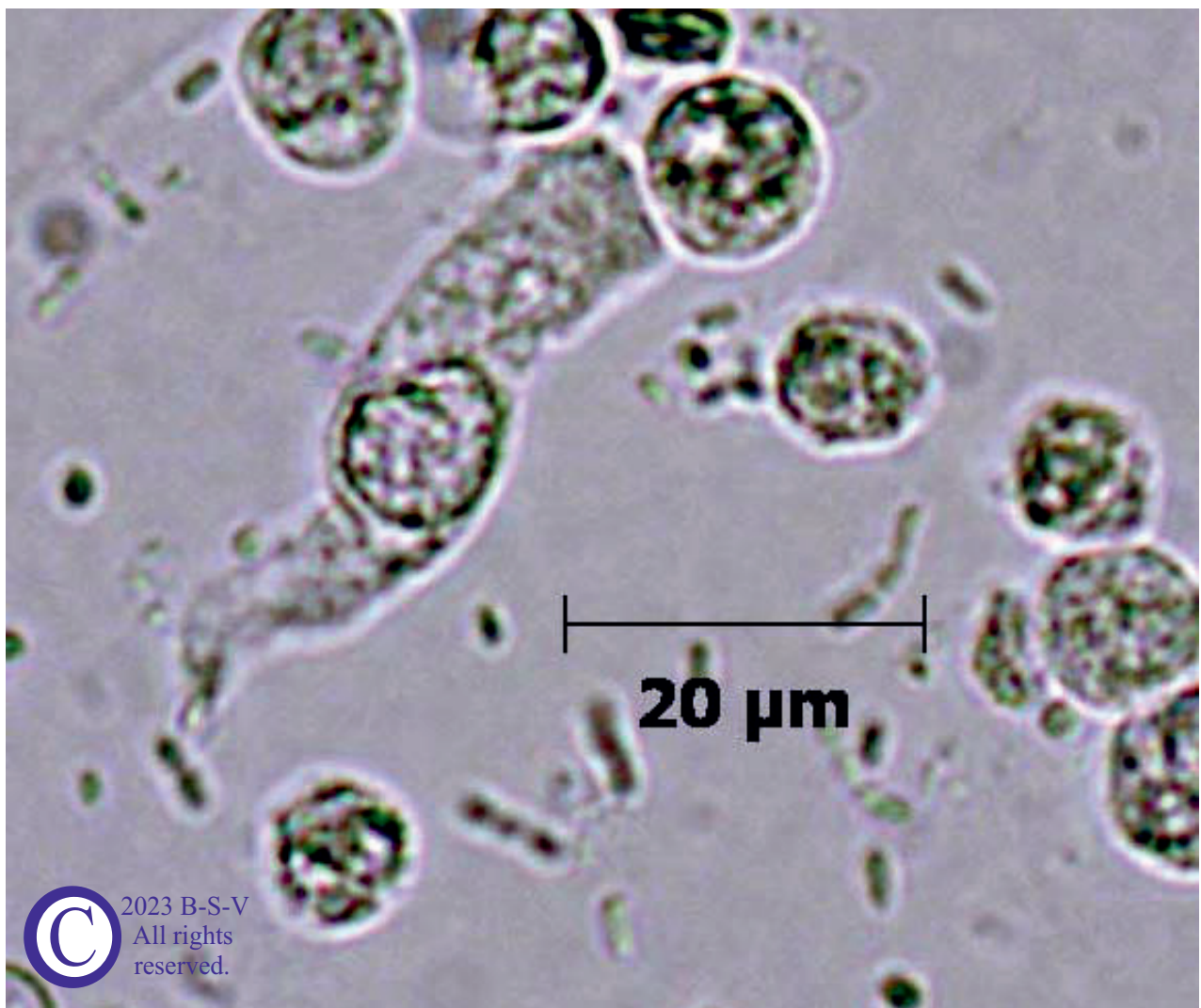

zylinderförmiges Urothel

Pseudozylinder

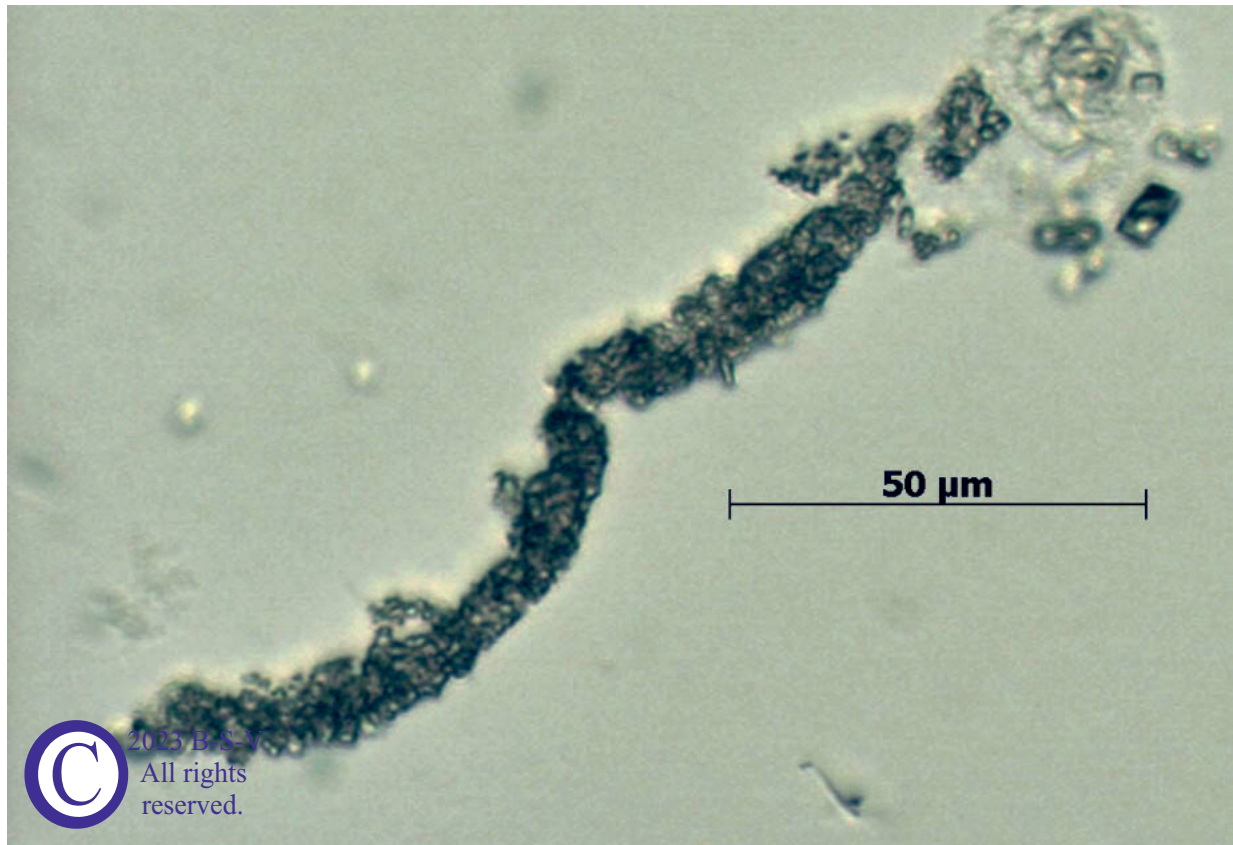

zylinderartig gelagerte Oxalate

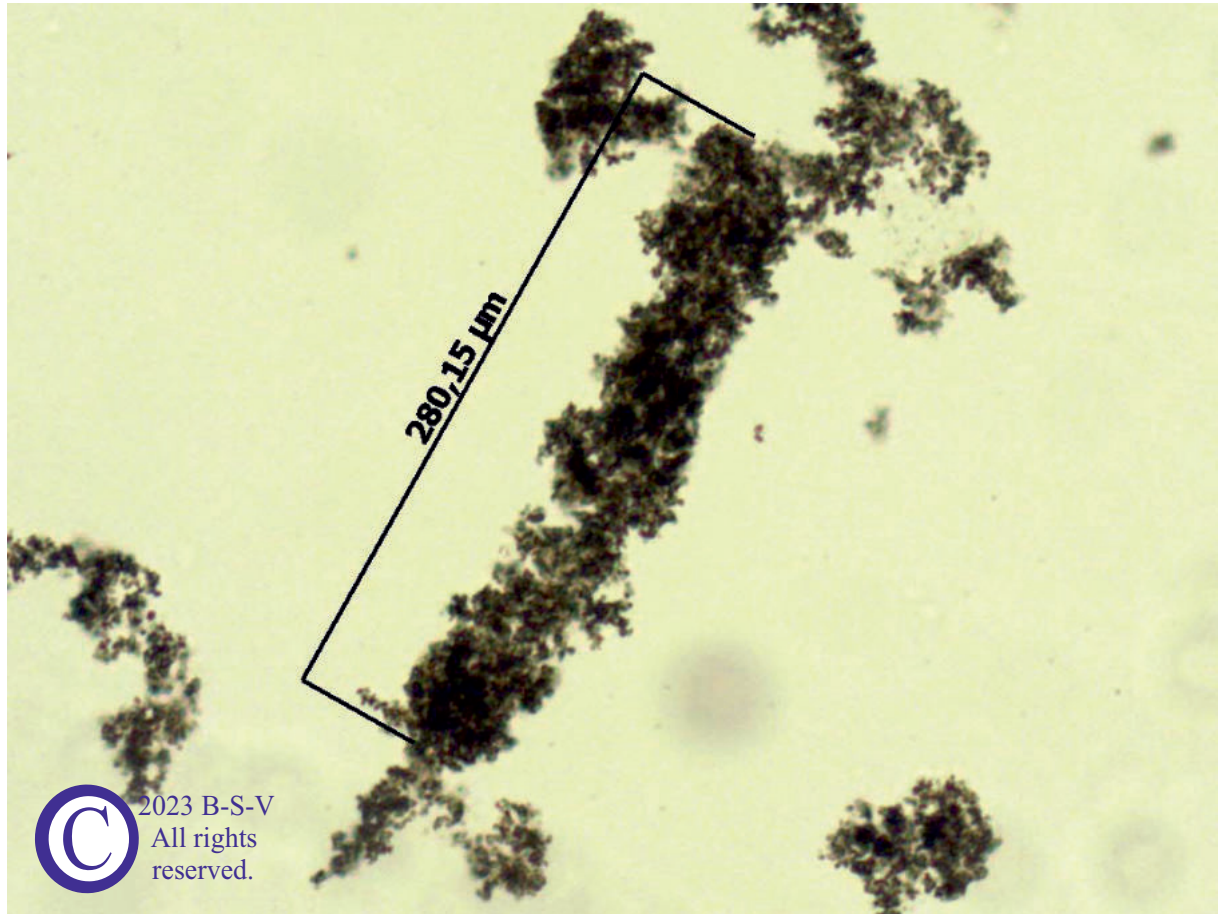

Uratzylinder

Pseudozylinder



zylinderartig gelagerte Urate



in Zylinderform lagernde Oxalate